Atlante, epistrofeo e 3^a vertebra cervicale

Atlante (visione superiore)



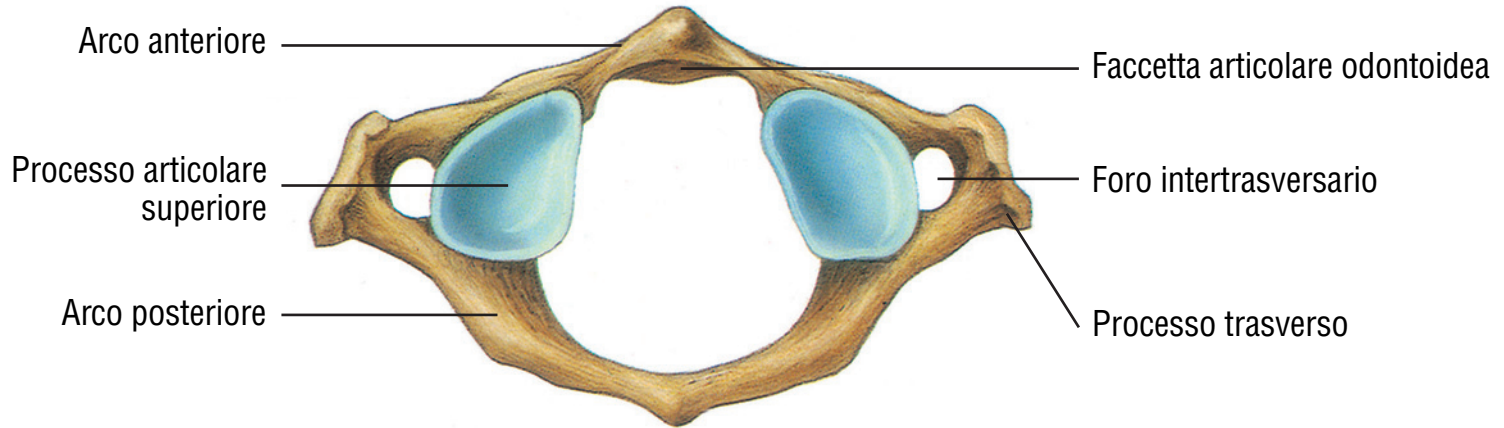

Epistrofeo (visione postero-superiore)



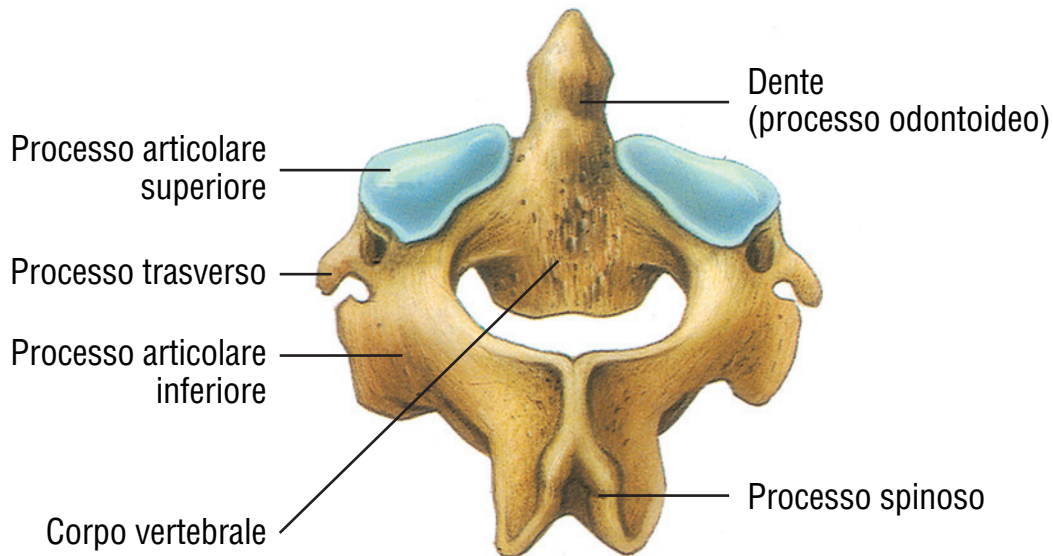

3^a vertebra cervicale (visione superiore)

